

Alexis LACOUT

Femme de 64 ans

ATCD de néoplasie pulmonaire du culmen opérée

Suivi scanner

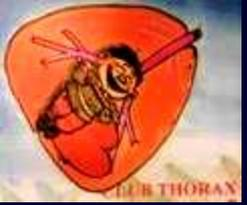

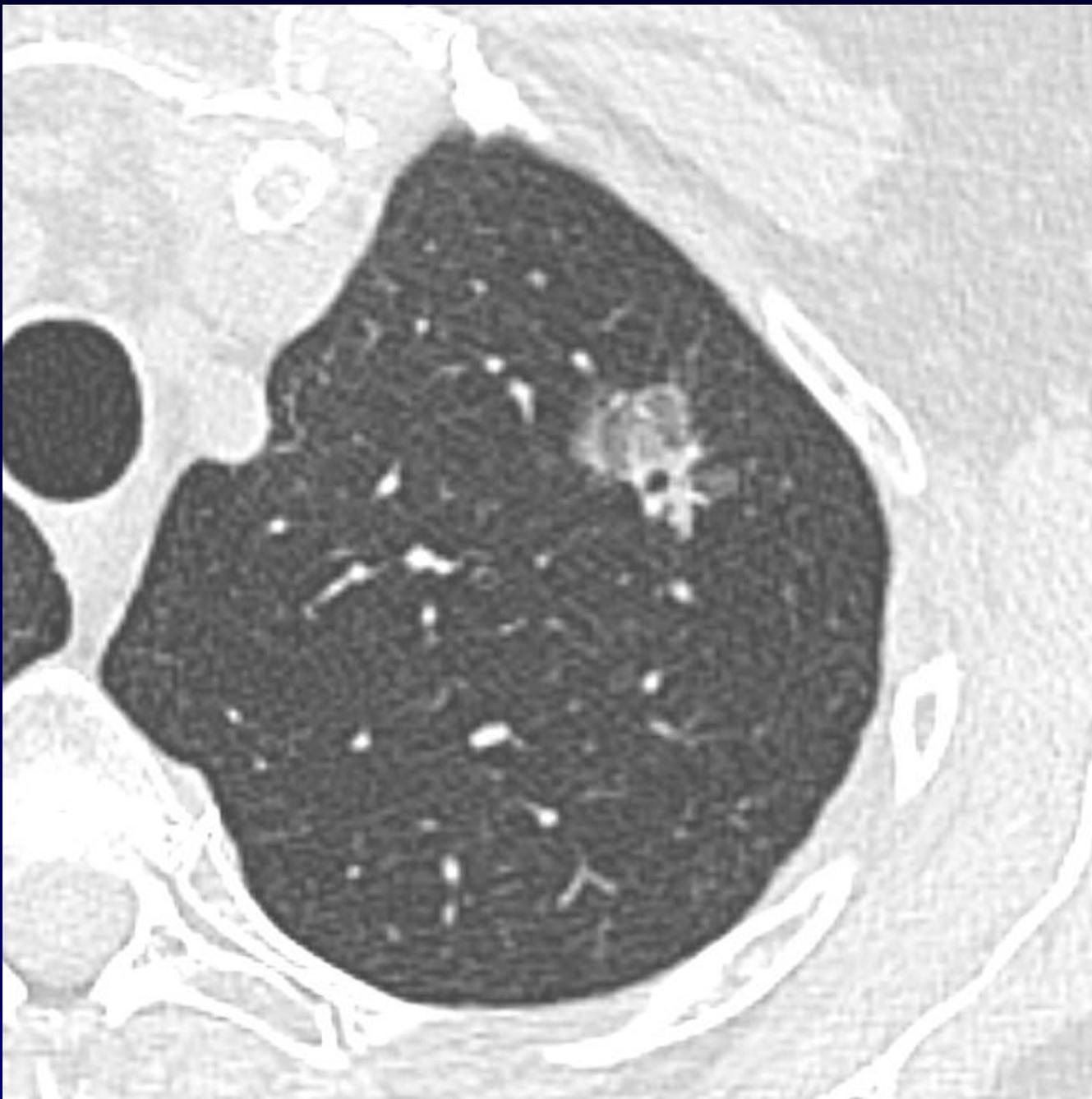

Pré op



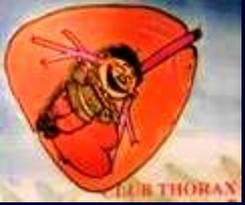

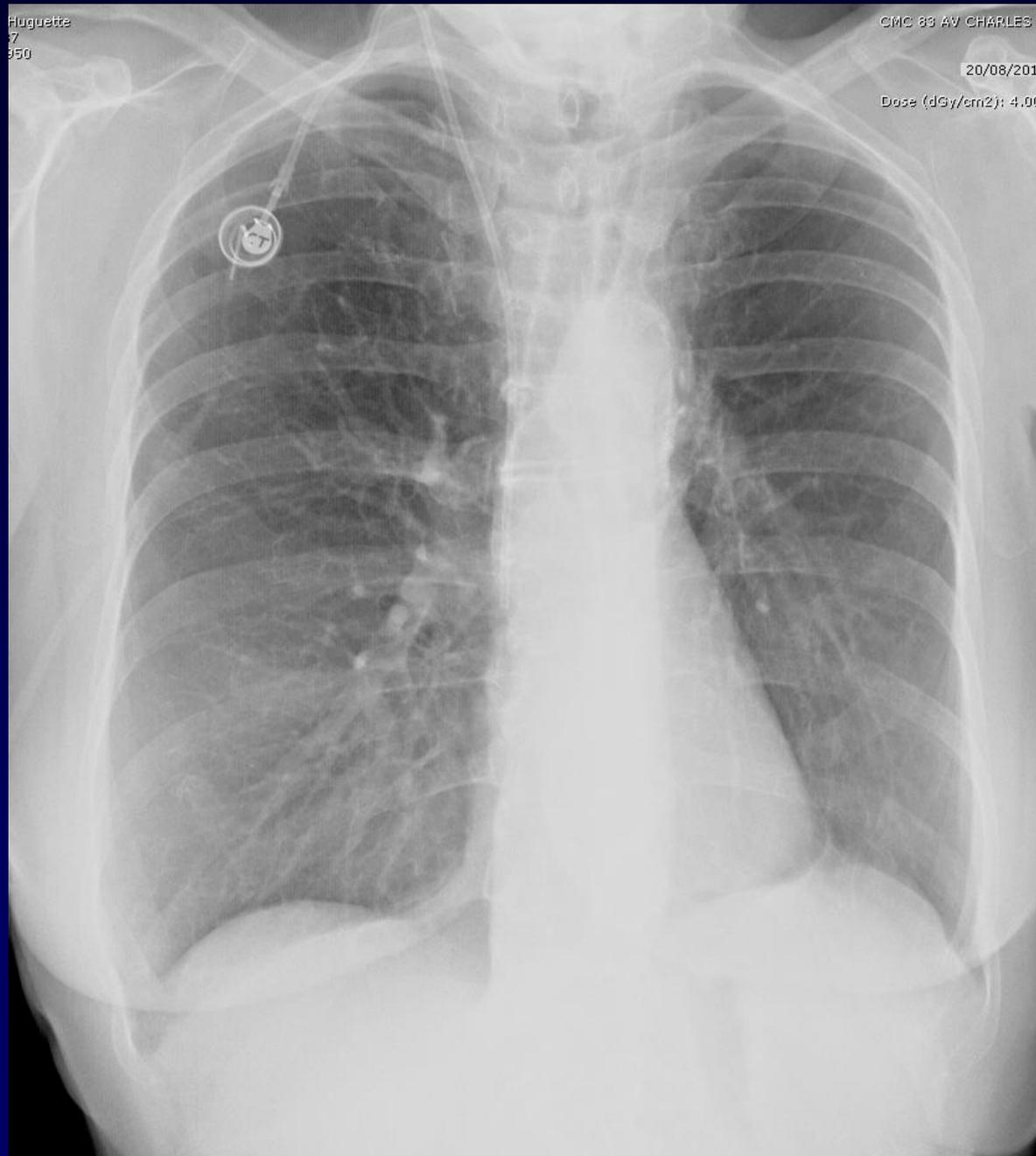

Post op







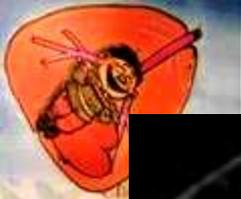

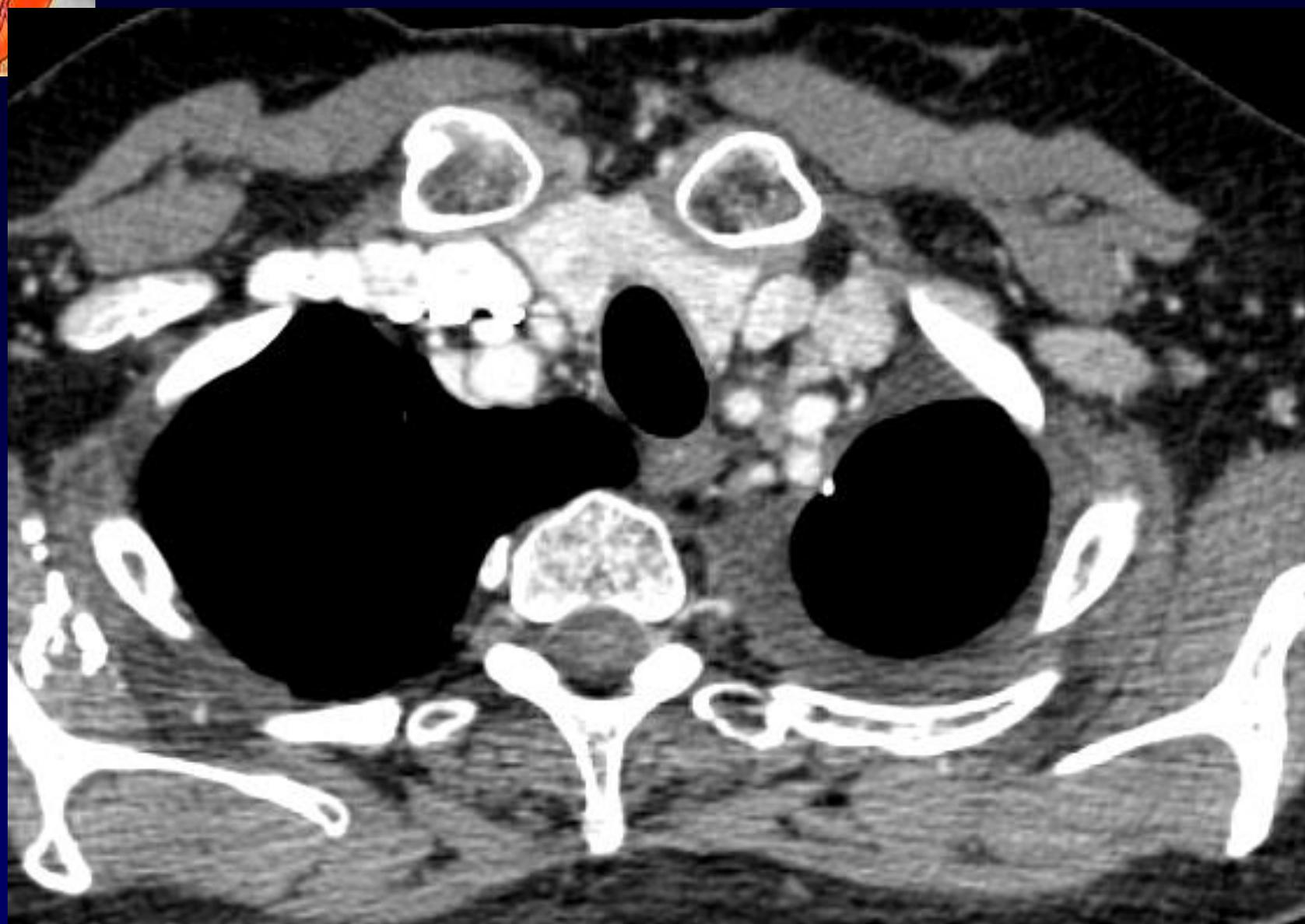

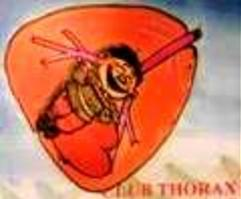

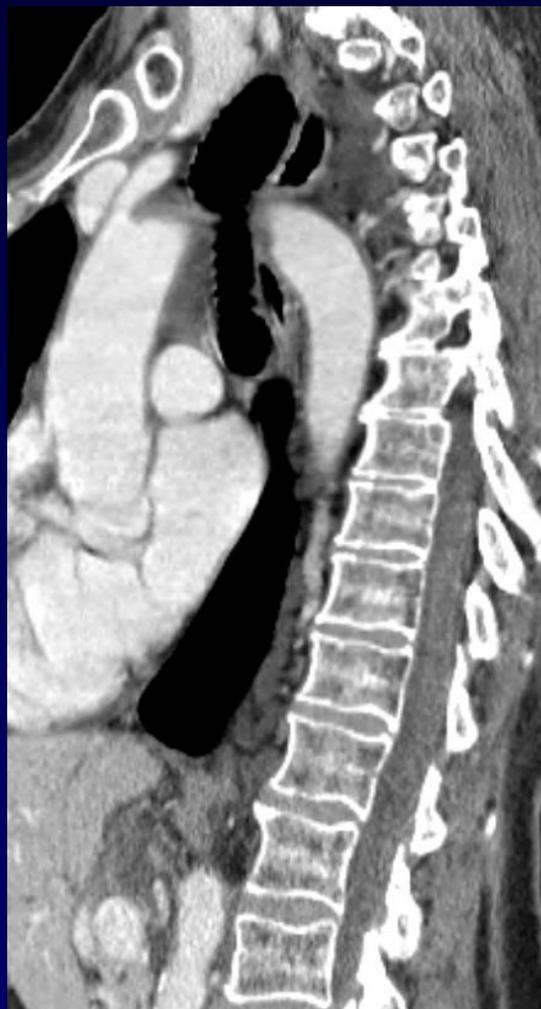

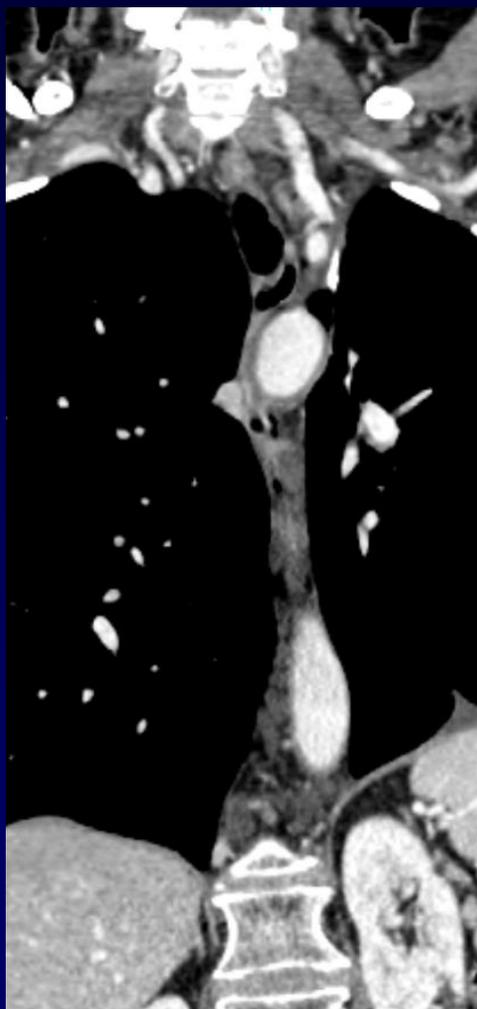

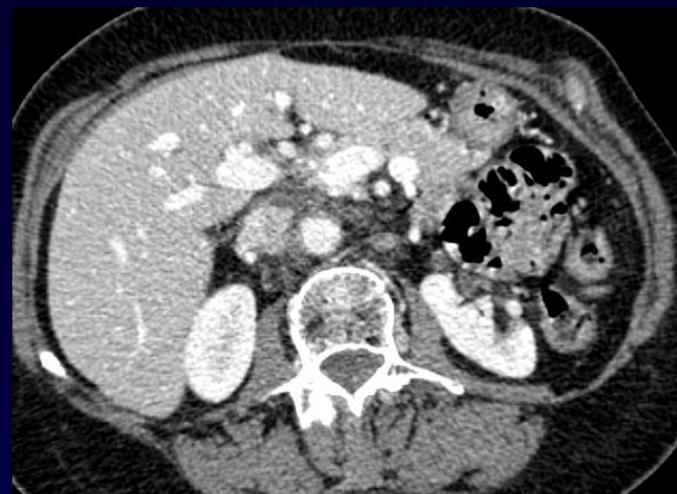

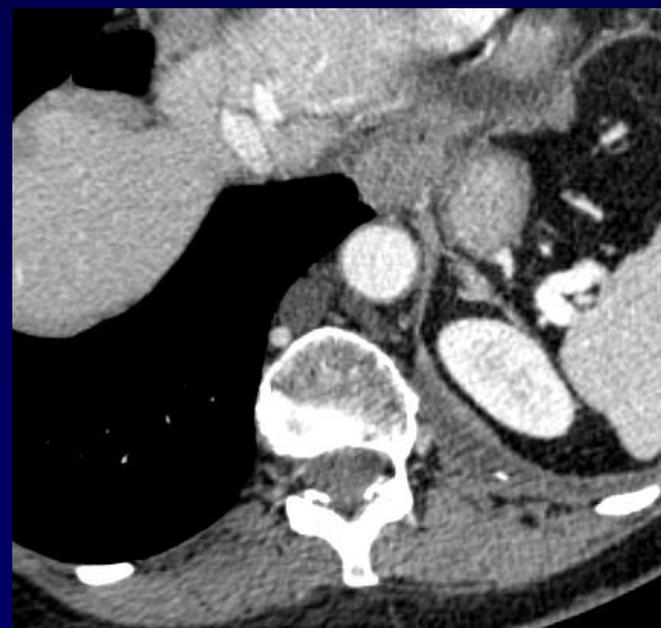

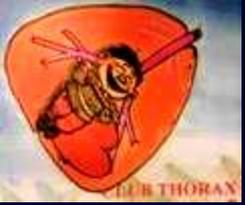

Diagnostic ?



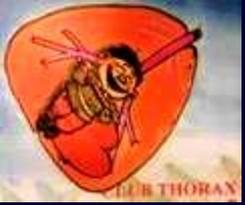

Diagnostic ?

Suspicion d'atteinte du canal thoracique

Infiltration coeliaque

Dilatation canaliculaires médiastinales